# Different Diagnostic Findings in patients with Gross Hematuria on Computed Tomography Urography

TEHREEM ATA<sup>1</sup>, SARAH MARYAM<sup>2</sup>, MUHAMMAD ZAKIR<sup>3</sup>, SAAD QAYYUM<sup>4</sup>, SYED MUHAMMAD YOUSAF FAROOQ<sup>5</sup>, MEHREEN FATIMA<sup>6</sup>, AMJAD IQBAL<sup>7</sup>, SYED ARSLAN GILANI<sup>8</sup>, MUHAMMAD SHAFIQ<sup>9</sup>, ALISHBA TARIQ<sup>10</sup>, HIRA KHAN<sup>11</sup>, LEENA<sup>12</sup>, SIDRA SAJJAD<sup>13</sup>, AIMEN BATOOL<sup>14</sup>, AMNA SIAL<sup>15</sup>, MUHAMMAD ZAIN UL ABIDIN<sup>16</sup>

1.9.10.11.12.13.14.15.16 Medical Imaging Doctor University Institute of Radiological Sciences and Medical Imaging Technology, Faculty of Allied Health Sciences the University of Lahore, Lahore Pakistan.

<sup>2</sup>Assistant Professor University of Lahore

<sup>3</sup>Senior Lecturer University of Lahore

<sup>4</sup>Assistant professor, Shalimar Medical and Dental College Lahore.

<sup>5</sup>Research Incharge University of Lahore

<sup>6</sup>Biostatician, Assistant professor University of Lahore

<sup>7</sup>Assistant professor University of Lahore

<sup>8</sup>Lecturer, The University of Lahore Correspondence to Dr Muhammad Zain Ul Abidin, E-mail: zainrao750@gmail.com, Contact No: +92302-4848052

## ABSTRACT

**Background:** In urine, the presence of abnormal quantity of RBCs is Hematuria. Computed Tomography Urography ability for assessing urothelium and renal parenchyma within particular examination also provides insight into morphological and functional urinary system which may help the physician in better treatment and management of their patients.

Aim: To evaluate different diagnostic findings into patients presenting with gross Hematuria on CTU.

**Methodology:** A descriptive study was conducted at Shalamar Hospital Lahore. Data of 113 participants were designated done suitable sample method. For analysis of data 24 SSPS version was used.

**Results:** Out of total number of 113 patients, comprising Out of total number of 113 patients, 33 (29.2%) were females and 80 (70.8%) were males. Out of 113 patients, 42 (37.2%) patients had gross haemutria, 40 (35.4%) had macroscopic haemutria and 31 (27.4%) had no haemutria. 25 (22.1%) patients had nephrolithiasis and 88 (77.9%) had not nephrolithiasis. 20 (17.7%) patients had PUJ calculus and 93 (82.3%) had PUJ calculus. 14 (12.4%) patients had urinary tract masses and 99 (87.6%) patients had not urinary tract masses. Out of 113 patients, 58 (51.3%) patients had no calculus and 10 (8.8%) had calculus at distal pole, 30 (26.5%) had calculus at mid pole and 15 (13.3%) had calculus at proximal pole. Mid ureter is the most frequent site for urolithiasis. 27 (23.9%) patients had prostatic abnormalities and 86 (76.1%) patients had not prostatic abnormalities.

**Conclusion:** This study concluded that the utility of CTU is now widely recognized as well as has grown to be the Imaging of choice to evaluate of asymptomatic Hematuria. In our study gross Hematuria are most common in males. The most common site for cause of Hematuria was ureteric calculi and least common site was nephrolithiasis.

Keywords: Hematuria, Intravenous Urography, Urolithiasis, pelvic ureteric junction

## INTRODUCTION

The Hematuria may be whichever disgustingly evident (Macro-Hematuria) or else merely obvious underneath Microscope (Micro-Hematuria). The term Hematuria is a Greek word Hema means blood as well as Ouron means urine for referring the presence of blood in urine. While blood may be seeing through naked eye is macro-hematuria and it requires investigation. In condition of micro-hematuria, blood only sees under microscope. Hematuria can be examined when concentration as low as 1ml blood per liter urine<sup>2,3,4</sup>. Macro-scopic Hematuria is for the most ordinary sign of tumor of upper urinary tract.<sup>8</sup> Hematuria be able to indicate grave ailment like upper urinary tract urothelial cell carcinoma a(UUT-UCC), urinary tract stones and cancer of bladder<sup>5</sup>.

CTU is the new analytical imaging examination provides inclusive assessment of lower and upper urinary tract. It is defensible the same as first line examination of Macroscopic Hematuria.<sup>6</sup> CTU is rising as one stop analytic method which offers meticulous assessment of stones in urinary tract, urothelial neoplasm as well as masses of kidney in single assessment. CTU is stated as multi-detector computed Tomography Examination of kidney, bladder as well as ureters among as a minimum single series of imaging attained throughout Excretory Phase subsequent to I.V. Contrast Administration.<sup>7</sup> Reason to use the CTU to investigate the Hematuria eventually based upon lofty analytic accurateness for series of Excretory Phase for Urothelial Imaging, particularly for Upper Urinary Tract Urothelial Cell Carcinoma.<sup>9</sup>

Aim is finding different underlying finding within patients presenting with gross Hematuria. We observe those patients on CTU to evaluate whole urinary tract for any anomaly.

Received on 14-09-2021 Accepted on 25-03-2022

## MATERIAL AND METHODS

A descriptive study was conducted after approval of Ethical Review Board at university of Lahore faculty of Allied Health sciences, Lahore. On the basis of diagnosis inclusion criteria were included adult patients of both genders for CTU. And patients who are willing to participate. In exclusion Criteria excluded the Patient present with any known renal pathologies. Data were collected with help of convenient sampling technique according to the age, gender and renal calculi , hematuria , site of renal calculi and renal masses. Total sample size was113. After collection data were managed in Microsoft excel sheet and were analysed SPSS version 21 was used for data analysis.

## RESULTS

Out of total number of 113 patients, 33(29.2%) were females and 80(70.8%) were males. Out of 113 patients, 42(37.2%) patients had gross haemutria, 40(35.4%) had macroscopic haemutria and 31 (27.4%) had no haemturia. 25(22.1%) patients had nephrolithiasis and 88(77.9%) had not nephrolithiasis. 20(17.7%) patients had PUJ calculus and 93(82.3%) had PUJ calculus. 14(12.4%) patients had urinary tract masses and 99(87.6%) patients had not urinary tract masses. Out of 113 patients, 58 (51.3%) patients had no calculus and 10(8.8%) had calculus at distal pole, 30 (26.5%) had calculus at mid pole and 15(13.3%) had calculus at proximal pole. Mid ureter is the most frequent site for urolithiasis. 27(23.9%) patients had prostatic abnormalities.

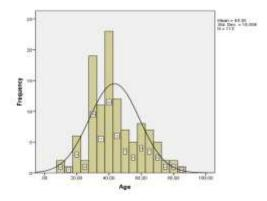

Cross tabulation between gender and gross haematuria

		GRO			
		Gross	Macroscopic	NO	Total
Female	Count	11	11	11	33
	% within Gender	33.3%	33.3%	33.3%	100.0%
Male	Count	31	29	20	80
	% within Gender	38.8%	36.3%	25.0%	100.0%
Total	Count	42	40	31	113
	% within Gender	37.2%	35.4%	27.4%	100.0%

Cross tabulation shows that out of total number of 113 patients, 11 females had gross haematuria and 11 had microscopic and 11 had no haematuria, 31 male had gross haematuria, 29 had macroscopic and 20 had no haematuria.

Cross tabulation between gender and urinary tract masses

		Urinary	Urinary Tract Masses	
		NO	YES	Total
Female	Count	30	3	33
	% within Gender	90.9%	9.1%	100.0%
Male	Count	69	11	80
	% within Gender	86.3%	13.8%	100.0%
Total	Count	99	14	113
	% within Gender	87.6%	12.4%	100.0%

Cross tabulation shows that out of total number of 113 patients 30 female had no urinary tract mass and 3 had masses, 69 males had no urinary tract masses and 11 had masses.

GROSS HAEMATURIA \* Site of Urinary Tract Calculi-Level of Ureter Crosstabulation

		Site of Urinary Tract Calculi-Level of Ureter				
GROSS HAEMATURIA		Distal	MID	NO	Proximal	Total
GROSS	Count	3	13	20	6	42
	% within GROSS HAEMATURIA	7.1%	31.0%	47.6%	14.3%	100.0%
MICRO-	Count	4	9	23	4	40
SCOPIC	% within GROSS HAEMATURIA	10.0%	22.5%	57.5%	10.0%	100.0%
NO	Count	3	8	15	5	31
	% within GROSS HAEMATURIA	9.7%	25.8%	48.4%	16.1%	100.0%
Total	Count	10	30	58	15	113
	% within GROSS HAEMATURIA	8.8%	26.5%	51.3%	13.3%	100.0%

Cross tabulation shows that mid site is more frequent for ureteric calculi causing gross haematuria

GROSS HAEMATURIA \* URINARY TRACT MASSES Crosstabulation

		Urinary Tr	act Masses	
GROSS HAEMATURIA		No	Yes	Total
Gross	Count	36	6	42
	% within gross haematuria	85.7%	14.3%	100.0%
Microscopic	Count	35	5	40
	% within gross haematuria	87.5%	12.5%	100.0%
No	Count	28	3	31
	% within gross haematuria	90.3%	9.7%	100.0%
Total	Count	99	14	113
	% within gross haematuria	87.6%	12.4%	100.0%

Cross tabulation shows that 6 patients had urinary tract masses causing gross haematuria, 5 patients causing microscopic haematuria, and 3 had masses but no haematuria.

GROSS HAEMATURIA \* Site of Urinary Tract Calculi-PUJ Crosstabulation

		Site of Urinary Tract Calculi-PUJ		
GROSS HAEMATURIA		NO	YES	Total
GROSS	Count	34	8	42
	% within GROSS HAEMATURIA	81.0%	19.0%	100.0%
MICRO-	Count	30	10	40
SCOPIC	% within GROSS HAEMATURIA	75.0%	25.0%	100.0%
NO	Count	29	2	31
	% within GROSS HAEMATURIA	93.5%	6.5%	100.0%
Total	Count	93	20	113
	% within GROSS HAEMATURIA	82.3%	17.7%	100.0%

Cross tabulation shows that 8 patients had PUJ calculi causing gross haematuria, 10 had microscopic haematuria and 2 had PUJ calculi but no history of haematuria.

Fig 1: Obstructing calculus in left mid ureter resulting in upstream mild hydronephroureter

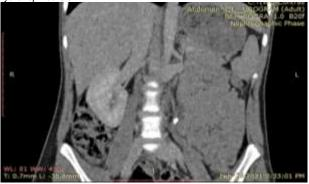

Fig 2: Right dysfunctional atrophic kidney with renal and ureteric calculi.

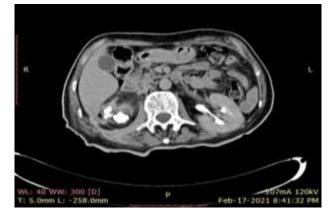

## DISCUSSION

In this study, evaluate different diagnostic finding in patients presented among gross Hematuria on CTU. On the basis of diagnostic performance to evaluate the underlying risk of clinically significant pathologies including age, gender, urolithiasis, urinary tract masses, prostatic abnormalities and finding of hematuria is important and the main strength of computed tomography urography is to image whole Upper Urinary Tract among elevated extent of Spatial declaration consent to detect the irregularity within Hematuria patients.

In Hematuria setting, Computed Tomography Urography is lately expected like assessment for evaluation of intact Urinary System as well as analyze likely Hematuria causes, counting Urolithiasis, additional Benign Etiologies, Renal Parenchymal lesion as well as Urothelial Neoplasm, therefore eliminate require intended for other Imaging<sup>10</sup>. In term of stage of cancer, Computed Tomography Urography may identify straight Peri-renal, Peri-ureteral as well as Extra-vesical Tumor increase as well as secluded meta-stases. Computed Tomography Urography too let extra full assessment of Renal Parenchyma as well as Peri-renal tissues moreover consent

improved assessment of blocked collect system than Excretory Urography.<sup>11</sup> Advantage of Computed Tomography Urography is finished likely through Multi-detector Helical Computed Tomography among Volumetric Acquisition that gives quick Acquisition of high resolution pictures furthermore let multi-planar re-construction<sup>12</sup>

In current study, the attempt was made to determine the role CT-Urography in Hematuria. Data were collected according to including age, gender, urolithiasis, urinary tract masses, prostatic abnormalities and finding of Hematuria. Data of Table shows that out of total number of 113 patients, comprising 33(29%) were females and 80(70%) were males collected from Sharif City Hospital Lahore and Shalimar Hospital Lahore.

Albani et al. found out the worth of Computed Tomography Urography like an option to IVU used for first assessment for Hematuria patients. Examination of 2 separate matchless patients group (n = 259) revealed that Computed Tomography Urography was considerably additional susceptible than IVU to detect Upper Tract Disease (94.1% vs. 50 %)13.

Wang et al., 2010 performed the study on adult patients of Hematuria who underwent the Computed Tomography Urography over period of 2.5 years. Computed Tomography Urography accuracy was 0.996, 0.958 and 1.000. In our study Out of total number of 195 patients comprising 58 had Hematuria and 137 had not haematuria<sup>14</sup>.

Amin Z et al., exposed extremely elevated Computed Tomography Urography specificity and sensitivity in comparison of this present study. According to their results, NPV of Computed Tomography Urography was 91.6%, PPV was 96.8%, specificity was 95.6% as well as sensitivity was 93.6% with 94.6% accuracy. Accuracy of Computed Tomography KUB according to results to diagnose the urolithiasis was 96.39%.<sup>15</sup> Like in another study, Computed Tomography Urography identify 23 patients of urolithiasis become cause for Hematuria including VUJ, PUJ, renal, and ureteric calculi moreover that constitutes to about 40% in total therefore become chief reason of Hematuria. Similar study, CTU role for initial evaluation of Hematuria by Albani JM et al., 2007 described the sources of Hematuria in the 107 patients as well as they found that urolithiasis (26%) was common cause of Hematuria. In present study, the main common location of urolithiasis was ureteric (35%) followed by VUJ. Mahmud MA et al in 2015, studied the main cause of Hematuria was urolithiasis in about 24% patients. While in present study, out of total number of 113 patients comprising 25 patients had nephrolithiasis and 88 had not nephrolithiasis, 20 patients had PUJ calculus and 93 had PUJ calculus.<sup>16</sup> On the other hand, In our results there were 2 females had calculi at distal ureter, 9 female had mid ureteric calculi, 6 had proximal ureteric calculi and 16 had no calculi, 8 males had distal ureteric calculi, 21 had mid ureteric calculi, 9 had proximal ureteric calculi and 42 had no calculi17

Sierakowski, et al.2010 conduct a study about the common cause of Hematuria such as ureteral, bladder and renal calculi. 12% people develop stones of kidney at some point during life time. Unenhanced helical computed tomography is the best evaluating modality for calculi. It is also helpful to detect the non-obstructing calculi in patients with urinary symptoms<sup>18</sup>. Though conservative radiography can assist identify Urinary Calculi, not like perceptive while Unenhanced-CT. Unenhanced part of our Computed Tomography assessment gives best assessment of every Urinary Calculi and assessment to obstruct associated with calculi19.

Computed Tomography Imaging is more sensitive test to evaluate cancer of bladder range from 79% - 89.7%, among 91% -94.7% specificity. Furthermore, Computed Tomography is more perceptive than IVU or Ultrasonography to identify the lesions of upper tract20

Mainly Computed Tomography Urography is able to recognize Hematuria cause in 33% to 43% cases<sup>21</sup>. The overall specificity is 89% to 97% and sensitivity is 92% to 100% to identify the cause of Hematuria. Recent minute metanalysis demonstrated a joint 99% specificity and 96% sensitivity. Computed Tomography Urography too executes fine in Lower Urinary Tract<sup>22</sup>. According to result of our study out of 113 patients, 42(37.2%) pateints had gross haemutria, had macroscopic haemtuira and 31(27.4%) 40(35.4%) had no haemturia, 27 (23.9%) patients had prostatic abnormalities and 86(76.1%) patients had not prostatic abnormalities.

## CONCLUSION

This study concluded that the utility of CTU is now widely recognized as well as has grown to be the Imaging of choice to evaluate of asymptomatic Hematuria. In our study gross Hematuria are most common in males. The most common site for cause of Hematuria was ureteric calculi and least common site was nephrolithiasis. Funding Source: No Funding Source.

Conflict of Interest: No Conflict of Interest.

#### REFERENCES

- 1. Tilak P, Hyder ZZ, Moeller A, Doran TJ, Patel SG. Evaluation and Workup of Hematuria in Adults. Physician Assistant Clinics. 2018;3(1):23-35.
- Matulewicz RS, Meeks JJ. Blood in the urine (hematuria). Jama. 2 2016;316(14):1508-.
- Wong KY, Chaudhry M, Hamm R, Belfield J. Radiological investigation of 3. haematuria in 2016. Journal of Clinical Urology. 2016;9(5):300-7.
- 4 Osman NSM. Assessment of Renal System in Patients with Haematuria Using Ultrasonography: Sudan University of Science and Technology; 2017. Elbouaeshi A, Rayani A, Irheem M, Habas E. Causes and diagnostic
- 5. significance of macroscopic hematuria in children and young adults. Libyan Journal of Medical Sciences. 2017;1(3):72.
- 6. Hughes KE, Drake T, Hamm R. Investigation of two week wait referred haematuria patients in the UK: A national survey. Journal of Clinical Urology. 2015;8(5):306-14.
- Higashihara E, Nishiyama T, Horie S, Marumo K, Mitarai T, Koyama T, et al. 7. Hematuria: definition and screening test methods. International journal of urology. 2008;15(4):281-4.
- 8 Moloney F, Murphy KP, Twomey M, O'Connor OJ, Maher MM. Haematuria: an imaging guide. Advances in urology. 2014;2014. Wang J-H, Shen S-H, Huang S-S, Chang C-Y. Prospective comparison of
- 9 unenhanced spiral computed tomography and intravenous urography in the evaluation of acute renal colic. Journal of the Chinese Medical Association. 2008;71(1):30-6.
- Klaipetch A, Namwongprom S, Ekmahachai M, Lojanapiwat B. Excretory 10. urography and renal scintigraphy for chronic obstructed kidney: does nonopacity mean nonsalvageability? Singapore Med J. 2013;54(5):267-70. Grossfeld GD, Litwin MS, Wolf JS, Hricak H, Shuler CL, Agerter DC, et al.
- 11. Evaluation of asymptomatic microscopic hematuria in adults: the American Urological Association best practice policy-part II: patient evaluation, cytology, voided markers, imaging, cystoscopy, nephrology evaluation, and follow-up1. Urology. 2001;57(4):604-10.
- 12. McCarthy CL, Cowan NC. Multidetector CT urography (MD-CTU) for
- urothelial imaging. InRadiology 2002 Nov 1 (Vol. 225, pp. 237-237). 820. Jenkins D, Winyard PJ, Woolf AS. Immunohistochemical analysis of Sonic 13. hedgehog signalling in normal human urinary tract development. Journal of anatomy. 2007 Nov;211(5):620-9.
- Kong XT, Deng FM, Hu P, Liang FX, Zhou G, Auerbach AB, Genieser N, 14. Nelson PK, Robbins ES, Shapiro E, Kachar B. Roles of uroplakins in plaque formation, umbrella cell enlargement, and urinary tract diseases. The Journal of cell biology. 2004 Dec 20;167(6):1195-204.
- Mullen KM, Sahni VA, Sadow CA, Silverman SG. Yield of urinary tract 15. cancer diagnosis with repeat CT urography in patients with hematuria. American Journal of Roentgenology. 2015 Feb;204(2):318-23.
- Leonidas JC, Schwartz R, Schwartz AM, McCauley RG, Darling DB. The 16 one-film urogram in urinary tract infection in children. American journal of roentgenology. 1983 Jul 1;141(1):61-4.
- Grossfeld GD, Litwin MS, Wolf JS, Hricak H, Shuler CL, Agerter DC, Carroll PR. Evaluation of asymptomatic microscopic hematuria in adults: the American Urological Association best practice policy-part II: patient evaluation, cytology, voided markers, imaging, cystoscopy, nephrology evaluation, and follow-up1. Urology. 2001 Apr 1;57(4):604-10.
- Silverman SG, Leyendecker JR, Amis Jr ES. What is the current role of CT 18. urography and MR urography in the evaluation of the urinary tract?. Radiology. 2009 Feb;250(2):309-23.
- Davis R, Jones JS, Barocas DA, Castle EP, Lang EK, Leveillee RJ, Messing EM, Miller SD, Peterson AC, Turk TM, Weitzel W. Diagnosis, evaluation and 19. follow-up of asymptomatic microhematuria (AMH) in adults: AUA guideline. The Journal of urology. 2012 Dec;188(6S):2473-81. Mishriki SF, Nabi G, Cohen NP. Diagnosis of urologic malignancies in
- 20. patients with asymptomatic dipstick hematuria: prospective study with 13 years' follow-up. Urology. 2008 Jan 1;71(1):13-6.
- Madeb R, Golijanin D, Knopf J, Davis M, Feng C, Fender A, Stephenson L, Messing EM. Long-term outcome of patients with a negative work-up for 21. asymptomatic microhematuria. Urology. 2010 Jan 1;75(1):20-5.
- Liu W, Mortelé KJ, Silverman SG. Incidental extraurinary findings at MDCT 22 urography in patients with hematuria: prevalence and impact on imaging costs. American Journal of Roentgenology. 2005 Oct;185(4):1051-6.